



Long-Term Control of Oligometastatic Prostate Cancer After Stereotactic Body Radiotherapy in the Absence of Androgen Deprivation Therapy: A Case Report

Mark C. Markowski,¹ Philip Imus,¹ Jean L. Wright,² Douglas Schottenstein,³ Channing J. Paller¹

Clinical Practice Points

- A subset of patients with oligometastatic prostate may be effectively treated with focal radiotherapy.
- Randomized prospective clinical trials are underway to determine the overall survival benefit of stereotactic radiation in treatment-naive oligometastatic prostate cancer.

Clinical Genitourinary Cancer, Vol. 15, No. 5, e839-42 © 2017 Elsevier Inc. All rights reserved.

Keywords: PSA, Radiation, SBRT

Introduction

Prostate cancer is a common malignancy with favorable clinical outcomes after therapy for localized disease. A subset of men will develop a biochemical recurrence of their cancer with a rising prostate-specific antigen (PSA) value. In the absence of metastases, treatment of biochemically recurrent prostate cancer remains controversial. Several clinical parameters (ie, PSA doubling time, Gleason score, time to biochemical recurrence) may inform clinical decisions in patients with biochemical recurrence, favoring initiation of androgen deprivation therapy (ADT).¹ Upon developing metastatic prostate cancer, continuous ADT is the standard-of-care treatment for what has long been considered an incurable disease. Recently, oligometastatic disease has emerged as a distinct clinical state with a tumor burden intermediate to localized and extensive systemic disease, which can be effectively treated with local therapies.² Patients with controlled local sites of disease (ie, prostatectomy) and fewer than 5 metastatic sites may be candidates for stereotactic body radiotherapy (SBRT).³ A recent prospective study

reported that select patients with oligometastatic disease were long-term survivors after SBRT.⁴ In prostate cancer, a pooled analysis of multiple studies suggested that SBRT for oligometastatic disease was safe and resulted in prolonged progression-free survival.⁵ Moreover, second and third SBRT treatments provided to patients with 3 or fewer sites of metastatic disease were associated with prolonged ADT-free survival.⁶ Prospective studies evaluating the effect of SBRT on overall survival in prostate cancer are ongoing.

Treating oligometastatic prostate cancer as a separate disease entity remains controversial. Current evidence suggests that sites of metastatic disease may represent a growth advantage of a particularly lethal clone of the cancer.⁷ It will prove especially challenging to determine whether these early sites of metastatic disease represent the first few flakes of a snowstorm or metastatic escape of a single clone. In the latter, SBRT may treat a potential lethal phenotype of the disease, whereas systemic ADT may be of more benefit to the former.

In this case report, we describe a patient with oligometastatic prostate cancer who was treated with SBRT in the absence of ADT and experienced a durable remission. While additional studies are needed, this case report provides anecdotal evidence that oligometastatic cancer is a distinct subset of metastatic disease. Select patients with metastatic prostate cancer may experience long-term disease control after local therapy without further treatment.

¹Department of Oncology

²Department of Radiation Oncology, Johns Hopkins University, Baltimore, MD

³New York Spine Medicine and Department of Anesthesiology, Weill Cornell Medicine, New York-Presbyterian, New York, NY

Submitted: Feb 1, 2017; Accepted: Feb 19, 2017; Epub: Feb 27, 2017

Address for correspondence: Mark C. Markowski, MD, PhD, Department of Oncology, Johns Hopkins Medical Institutions, Sidney Kimmel Cancer Center, CRB-1, 1650 Orleans St, Room 1M87, Baltimore, MD 21287
Fax: (410) 614-8397; e-mail contact: mmarko12@jhmi.edu

Case Presentation

A 73-year-old man with a significant cardiac history was initially found to have an elevated PSA of 4.7 ng/mL on routine laboratory

Oligometastatic Prostate Cancer

testing. He underwent an ultrasound-guided 12-core biopsy, which revealed Gleason 4 + 3 = 7 prostate adenocarcinoma with perineural invasion. He elected to undergo a radical prostatectomy with surgical pathology showing Gleason 4 + 5 = 9 adenocarcinoma with negative surgical margins and no metastases found in resected lymph nodes. One year after surgery, his PSA was measured at 2.9 ng/mL and continued to rise. The patient refused salvage radiation at the time. Magnetic resonance imaging of the abdomen and pelvis was negative for local recurrence and metastatic disease. ¹⁸F NaF positron emission tomography (PET) demonstrated 2 small foci of increased radiotracer uptake in the anterolateral right fifth rib and right iliac bone, as well as intensely active lesions in the right acetabulum and proximal femur consistent with oligometastatic prostate cancer (Figure 1A).

The patient refused ADT as the standard-of-care treatment option for metastatic hormone-sensitive prostate cancer. He was seen in consultation by clinicians in radiation oncology, who offered SBRT

to the 4 metastatic lesions. The patient was treated with 24 Gy over 3 fractions to the right femur/acetabulum and 15 Gy to each lesion in the right iliac wing and right fifth rib. Radiotherapy was completed without complication or toxicity. After 8 weeks, his PSA decreased from 6.22 to 2.6 ng/mL (Figure 2). Over the next several months, his PSA continued to decrease to a nadir of 0.24 ng/mL. After 18 months, his PSA began to rise. Repeat ¹⁸F NaF and DCFPyL PET imaging demonstrated a 1.1 cm sclerotic lesion in the right iliac wing consistent with a radiographic relapse (Figure 1B). The patient wished to pursue additional SBRT, and his single metastasis was treated to 24 Gy. No toxicities were observed after treatment. Two months after completing radiotherapy, his PSA decreased from 3.7 to 1.23 ng/mL, which has remained stable after additional follow-up.

Discussion

Until recently, the treatment paradigm for metastatic prostate cancer has focused on palliation. Conventional wisdom suggested

Figure 1 PET Imaging of Patient With Oligometastatic Prostate Cancer Before SBRT. (A) After Rising PSA Values, ¹⁸F NaF PET Imaging Was Performed to Evaluate for Metastatic Disease. Metastatic Lesions Were Observed in Right Fifth Rib With 3 Additional Discrete Sites in Right Lower Pelvis and Right Proximal Femur (Circles). (B) DCFPyL PET Imaging Demonstrating Radiotracer Uptake in Right Iliac Crest (Circle)



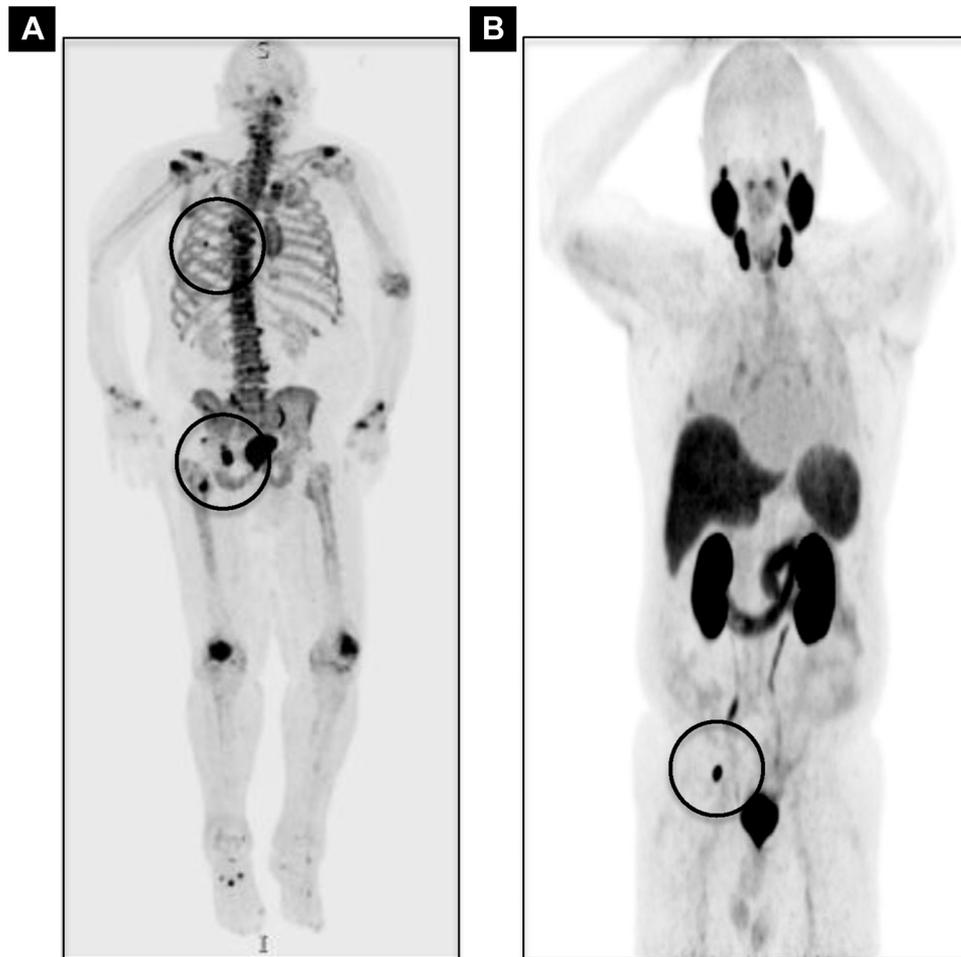

Abbreviations: PET = positron emission tomography; PSA = prostate-specific antigen; SBRT = stereotactic body radiotherapy.

Figure 2 Trend of PSA Values After Surgery and SBRT in Patient With Oligometastatic Prostate Cancer. After Radical Prostatectomy, Serum PSA Values Remained Persistently Elevated and Began Rising Within 1 Year. Patient Was Treated With SBRT With Subsequent Decrease in Serum PSA. After 18 Months, Serum PSA Rose to 3.7 ng/mL Before Second Course of SBRT. After Radiotherapy, Serum PSA Values Remained Stable



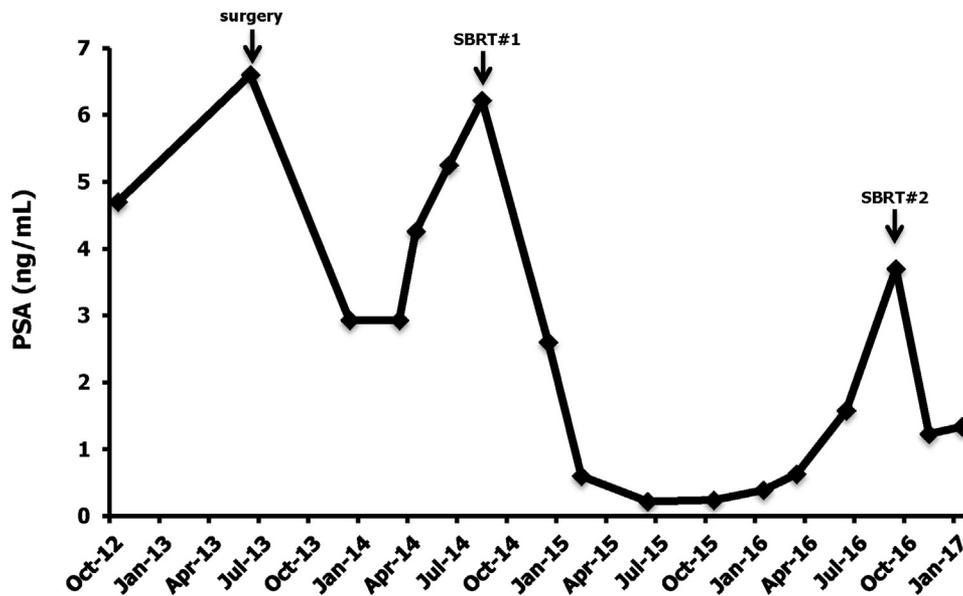

Abbreviations: PSA = prostate-specific antigen; SBRT = stereotactic body radiotherapy.

that metastatic disease was incurable. This case illustrates that select patients with limited metastatic burden may benefit from local treatment with SBRT. Interestingly, the patient we describe remained asymptomatic with low PSA values in the absence of ADT, suggesting that any residual disease is indolent. Whereas certain localized prostate cancers can be followed with active surveillance/watchful waiting as a result of favorable biology, the same principle may hold true in the post-SBRT setting for oligometastatic disease. Prostate cancer has significant intratumor heterogeneity, with certain clones predisposed to metastasize.⁷ Upon treatment of a metastatic deposit, the remaining disease may be followed with serial PSA testing and interval imaging, similar to the way patients with biochemically recurrent disease are treated. Systemic treatment may be significantly delayed.

Deferring systemic therapy in the form of ADT may have several advantages. First, by treating with radiation rather than ADT, the time to castration resistance may be delayed, potentially conferring a survival advantage.⁸ SBRT has already been shown to improve progression-free survival in oligometastatic prostate cancer, suggesting that the time to ADT initiation would also be increased. Several potential ancillary benefits may also result from delaying systemic therapy. Avoiding ADT may reduce the incidence of cardiovascular disease in at-risk individuals.⁹ After SBRT, this patient developed unstable angina, requiring percutaneous intervention with placement of a coronary stent. Foregoing or delaying ADT may prevent worsening of his underlying coronary artery disease. Quality of life after SBRT may also be improved without systemic therapy.¹⁰ Both ADT and chemotherapy can be difficult to tolerate,

resulting in significant toxicities and reduced quality of life. Further, early treatment with ADT may select for castration-resistant, aggressive prostate cancer. Within hormone-sensitive cancers, castration-resistant clones exist yet remain at a growth disadvantage.¹¹ In the setting of low testosterone, castration-resistant clones may be selected for and proliferate, which may theoretically worsen survival.¹² Thus, using radiation as a targeted therapy rather than ADT may slow the development of lethal prostate cancer.

Several areas of research in oligometastatic prostate are ongoing. Most importantly, prospective trials will determine whether there is an overall survival advantage to support the use of SBRT. The ORIOLE trial (NCT02680587) was recently opened to study time to progression in oligometastatic prostate cancer patients treated with SBRT versus observation. This case report provides anecdotal evidence of prolonged survival. Important questions remain, however. For example, the number of metastases that can be effectively treated and the anatomic sites most amenable to SBRT have yet to be established. A reasonable approach at this time is to utilize SBRT in those patients with a small number of metastases (4 or fewer) and easily accessible sites (ie, bone). Prospective studies are required to further characterize the respective roles of ADT and SBRT and the criteria by which to individualize therapy for patients with oligometastatic disease.

Conclusion

This case report supports the emerging evidence for oligometastatic prostate cancer as a distinct clinical state of disease and the effectiveness of SBRT in select patients.

Oligometastatic Prostate Cancer

Acknowledgments

Supported in part by the Sidney Kimmel Comprehensive Cancer Center at Johns Hopkins (National Institutes of Health grant P30 CA006973). The content is solely the responsibility of the authors and does not necessarily represent the official views of the National Cancer Institute or the National Institutes of Health.

Disclosure

The authors have stated that they have no conflict of interest.

References

1. Freedland SJ, Humphreys EB, Mangold LA, et al. Risk of prostate cancer-specific mortality following biochemical recurrence after radical prostatectomy. *JAMA* 2005; 294:433-9.
2. Hellman S, Weichselbaum RR. Oligometastases. *J Clin Oncol* 1995; 13:8-10.
3. Singh D, Yi WS, Brasacchio RA, et al. Is there a favorable subset of patients with prostate cancer who develop oligometastases? *Int J Radiat Oncol Biol Phys* 2004; 58:3-10.
4. Milano MT, Katz AW, Zhang H, et al. Oligometastases treated with stereotactic body radiotherapy: long-term follow-up of prospective study. *Int J Radiat Oncol Biol Phys* 2012; 83:878-86.
5. Ost P, Jereczek-Fossa BA, As NV, et al. Progression-free survival following stereotactic body radiotherapy for oligometastatic prostate cancer treatment-naive recurrence: a multi-institutional analysis. *Eur Urol* 2016; 69:9-12.
6. Decaestecker K, De Meerleer G, Lambert B, et al. Repeated stereotactic body radiotherapy for oligometastatic prostate cancer recurrence. *Radiat Oncol* 2014; 9:135.
7. Haffner MC, De Marzo AM, Yegnasubramanian S, et al. Diagnostic challenges of clonal heterogeneity in prostate cancer. *J Clin Oncol* 2015; 33:e38-40.
8. Martínez-Fernández MI, Pérez Gracia JL, Gil-Bazo I, Martínez-Monge R. Stereotactic body radiation therapy (SBRT) delays the emergence of castration resistance in patients with oligometastatic prostate cancer. *Clin Transl Oncol* 2016; 18:743-7.
9. O'Farrell S, Garmo H, Holmberg L, et al. Risk and timing of cardiovascular disease after androgen-deprivation therapy in men with prostate cancer. *J Clin Oncol* 2015; 33:1243-51.
10. Azzam G, Lanciano R, Arrigo S, et al. SBRT: an opportunity to improve quality of life for oligometastatic prostate cancer. *Front Oncol* 2015; 5, Article 101, 1-6.
11. Ahmed M, Li LC. Adaptation and clonal selection models of castration-resistant prostate cancer: current perspective. *Int J Urol* 2013; 20:362-71.
12. Bhattasali O, Chen LN, Tong M, et al. Rationale for stereotactic body radiation therapy in treating patients with oligometastatic hormone-naive prostate cancer. *Front Oncol* 2013; 3, Article 293, 1-7.